Signet Ring Cell Carcinoma of Urachal Origin Presenting as Irritative Lower Urinary Tract Symptoms and Pain Abdomen: A Rare Case Report

Surgery Section

AMIT VERMA¹, VINAY TOMAR²

ABSTRACT

Signet ring cell carcinoma of urachus is a very rare tumour. It generally presents as a high grade, high stage tumour and in most of the cases it has regional or distant metastasis at the time of presentation. It is known to have a uniformly poor prognosis. We present here a very interesting and rare case report of signet ring cell carcinoma of urachus in a 61-year-old male who presented with irritative lower urinary tract symptoms and pain abdomen. High index of suspicion led to the early diagnosis and timely surgical intervention. The patient is doing well on follow-up.

CASE REPORT

A 61-year-old male, non smoker presented to our hospital with pain lower abdomen, increased frequency of urination (about 15 times during day and 6 times during the night) and urgency of urination for last 6 months. His pain was dull, continuous, non colicky, non radiating and had no relation to food intake. There was no history of weight loss.

On physical examination, a well defined lump was palpable in the umbilical and hypogastic region, globular in shape, of approximate size 6×5cm, had smooth surface and regular margins all around. The rest of the physical examination was absolutely normal. Ultrasonography showed a solid heterogenous mass of size about 10×5cm above urinary bladder. Urine microscopy and urine cytology were absolutely normal. Computed Tomography (CT) of the abdomen showed a hypodense soft tissue density lesion of size 9×5×6cm in supravesical region with obliterated fat planes from the dome of urinary bladder and the lesion extended superiorly up to just below the umbilicus [Table/Fig-1]. Provisional diagnosis made was urachal remnant malignancy or the carcinoma urinary bladder.

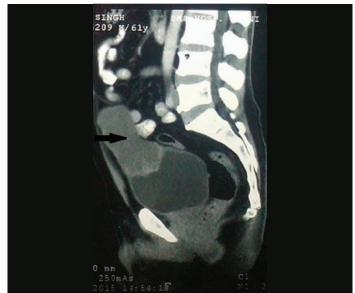

[Table/Fig-1]: Computed Tomography of abdomen film showing urachal mass (arrow) attaching the bladder dome.

Keywords: Poor prognosis, Radical cystectomy, Supravesical mass

The patient underwent cystoscopic examination, which showed a mass on the dome and anterior wall of the urinary bladder. A biopsy was taken from the mass which showed signet ring cell carcinoma [Table/Fig-2].

The patient underwent surgical exploration and a urachal mass extending up to the dome of urinary bladder and superiorly just below umbilicus was found. Radical cystectomy with en bloc excision of the urachal mass was done [Table/Fig-3] and orthotopic ileal neobladder was reconstructed. The patient is now doing well on regular follow-up.

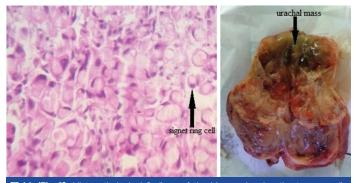

[Table/Fig-2]: Histopathological findings of the biopsy showing the tumour cells containing intracellular mucin-filled vacuole displacing the hyperchromatic nucleus to one side suggestive of signet ring cell carcinoma. [Table/Fig-3]: Excised enbloc specimen of radical cystectomy (cut open) showing urachal mass (arrow).

DISCUSSION

The urachus is a tubular structure connecting urinary bladder and the umbilicus. It has its origin from the regression of allantois during embryogenesis. After the third trimester, the urachus usually involutes as a fibrous cord [1]. However, a urachal remnant in the form of a tubular or cystic muscular structure can persist. It is most commonly found attaching the umbilicus to the bladder at the dome.

The urachal wall consists of the urothelium, subepithelial connective tissue and muscularis propria layers.

Urachal carcinomas are rare, accounting for less than 1% of all bladder cancers [2]. Although the urachal remnant has urothelium lining, most common carcinomas arising from it is

adenocarcinoma. It has been postulated that the oncogenesis of urachal adenocarcinoma involve a metaplastic process, as the urachal urothelium often exhibits glandular metaplasia [3]. An alternative theory is that some urachal adenocarcinoma, particularly the enteric type, arises from the enteric rest left behind in the urachus from the cloaca during embryogenesis [4]. A small proportion of these tumours show signet ring cell type [5].

Hue and Jacquin in 1863 first described the urachal cancer [6]. Mostofi et al., in 1955 proposed the criteria that a malignant epithelial tumour situated in the dome or anterior wall of urinary bladder should be considered urachal if it is mostly intramural and is not a secondary carcinoma [7]. Since then various modifications for the diagnostic criteria of urachal carcinoma has been made. The most commonly used criteria are that of Johnson et al., which includes the following [8]:

- Tumour in the dome or elsewhere in the midline of the bladder,
- Sharp demarcation between the tumour and the surface epithelium, and
- Absence of primary adenocarcinoma of another organ.

There had been very few case reports of urachal signet ring cell carcinoma in the literature. Morii et al., reported a case report of urachal signet ring cell carcinoma in a 65-year-old male whose chief complaint was haematuria [5]. Singh et al., reported 2 cases of urachal signet ring cell carcinoma and in both of them primary complaint of the patient was haematuria [9].

Haematuria or a suprapubic mass are the most common presenting complaints of the patients with urachal signet ring cell carcinoma [5]. When a patient presents with nonspecific symptoms like pain lower abdomen or irritative lower urinary tract symptoms as in our case, then a high index of suspicion is required because these symptoms are very common with benign conditions. These tumours generally present as high grade, high stage tumours and have a uniformly poor prognosis and in the majority of cases there are regional or distant metastasis at the time of presentation [10]. But high index of suspicion and timely intervention as in our case can bring good outcome.

CONCLUSION

Signet ring cell carcinoma of urachus often presents as a high grade, high stage tumour and has a uniformly poor prognosis, but high index of suspicion and timely intervention as in our case can bring good outcome.

REFERENCES

- Dhillon J, Liang Y, Kamat AM, Siefker-Radtke A, Dinney CP, Czerniak B, et al. Urachal carcinoma: a pathologic and clinical study of 46 cases. *Hum Pathol.* 2015;46:1808-14.
- [2] Siefker-Radtke AO, Gee J, Shen Y, Wen S, Daliani D, Millikan RE, et al. Multimodality management of urachal carcinoma: the M. D. Anderson Cancer Center experience. J Urol. 2003;169:1295-98.
- [3] Gopalan A, Sharp DS, Fine SW, Tickoo SK, Herr HW, Reuter VE, et al. Urachal carcinoma: a clinicopathologic analysis of 24 cases with outcome correlation. *Am J Surg Pathol.* 2009;33:659-68.
- [4] Grignon DJ, Ro JY, Ayala AG, Johnson DE, Ordóñez NG. Primary adenocarcinoma of the urinary bladder: A clinicopathologic analysis of 72 cases. *Cancer.* 1991;67:2165-72.
- [5] Morii A, Furuya Y, Fujiuchi Y, Akashi T, Ishizawa S, Fuse H. Urachal signet ring cell carcinoma. Int J Urol. 2007;14:360–61.
- [6] Hue L, Jacquin M. Colloid cancer of the anterior abdominal lombille and having invaded the bladder wall. *Union Med de la Siene Inf Rouen*. 1863;6:418. French
- [7] Mostofi FK, Thomson RV, Dean AL. Mucinous adenocarcinoma of urinary bladder. Cancer. 1955;8:741.
- [8] Johnson DE, Hodge GB, Abdul-Karim FW, Ayala AG. Urachal carcinoma. Urology. 1985;26:218-21.
- [9] Singh D, Singh A, Jain S, Arora R, Hara GS, Garg L, et al. Signet ring cell carcinoma of the urachus. *Int J Urol*. 2004;11:785-88.
- [10] Wood DP. Urothelial tumours of the bladder. In: Wein AJ, Kavoussi LR, Novick AC, Partin AW, Peters CA. editors. *Campbell Walsh Urology*. 10th edition. USA: Elsevier; 2012. pp. 2309-34.

PARTICULARS OF CONTRIBUTORS:

- 1. Resident, Department of Urology, SMS Medical College, Jaipur, Rajasthan, India.
- 2. Professor and Head, Department of Urology, SMS Medical College, Rajasthan, Jaipur, India.

NAME, ADDRESS, E-MAIL ID OF THE CORRESPONDING AUTHOR: Dr. Amit Verma.

Flat No. 202, Plot No. 565, Shivam Enclave, Gali No. 7, Raja Park, Jaipur-302004, Rajasthan, India. E-mail: dramver.ms@gmail.com

FINANCIAL OR OTHER COMPETING INTERESTS: None.

Date of Submission: Jan 16, 2016 Date of Peer Review: Mar 22, 2016 Date of Acceptance: Apr 15, 2016 Date of Publishing: Jul 01, 2016